

Reviews in Clinical Medicine



Vasculitic peripheral neuropathy

Mona Amini (MD)1*, Reza Boostani (MD)1, Maryam Sahebari (MD)2

¹Department of Neurology, School of Medicine, Mashhad University of Medical Sciences, Mashhad, Iran ²Department of Rheumatology, School of Medicine, Mashhad University of Medical Sciences, Mashhad, Iran

ARTICLE INFO	ABSTRACT
Article type	Primary systemic vasculitis in pre-capillary arteries is associated with pe-
Review article	ripheral neuropathy. In some types of systematic vasculitis about 60 % of
Article history	patients have peripheral nervous system (PNS) involvement. In vasculitic
Received: 5 Jan 2014	peripheral neuropathies (VPN) a necrotizing and inflammatory process
Revised: 21 Jan 2014	leads to narrowing of vasa nervorum lumen and eventually the appear-
Accepted: 28 Jan 2014	ance of ischemic lesions in peripheral nerves. Some features might be
Keywords Mononeuropathy Neuropathy Vasculitis	suggestive of VPN, like: axonal nerve degeneration, wallerian-like de- generation, and diameter irregularity of nerve. Peripheral nervous system (PNS) destruction during systemic vasculitides should be considered, due to its frequency and early occurrence in vasculitis progression. The first line treatment of non systematic VPNs is corticosteroid agents, but these drugs might worsen the VPNs or systemic vasculitis.

Please cite this paper as:

Amini M, Boostani R, Sahebari M. Vasculitic peripheral neuropathy. Rev Clin Med. 2014;1(1):25-28.

Introduction

Vasculitis is an autoimmune based disorder in which vessel walls have been destroyed by inflammatory events. These destructions lead to organic ischemic damage of different tissues and induce a wide spectrum of signs and symptoms (1). Systemic vasculitis is classified as primary (unknown etiology) and secondary (related to other pathological conditions such as connective tissue disease). Primary capillary arteries is associated with systemic vasculitis

*Corresponding author: Mona Amini. Department of Neurology, School of Medicine, Mashhad University of Medical Sciences, Mashhad, Iran E-mail: mona_amini61@yahoo.com Tel:09153139230 categorization depends on the diameter of involved vessel. Primary systemic vasculitis in pre-peripheral neuropathy; these are included PAN (Polyarteritis Nodosa), Wegener Granulomatosis, etc (2). Some of secondary systemic vasculitis which lead to peripheral neuropathy are Systemic Lupus Erythematosus (SLE), Sjögren Syndrome and non-Hodgkin lymphoma, etc (3). In Figure1 the classification of peripheral vasculitic neuropathy has been shown.

This is an Open Access article distributed under the terms of the Creative Commons Attribution License (http://creativecommons.org/licenses/by/3.0), which permits unrestricted use, distribution, and reproduction in any medium, provided the original work is properly cited.

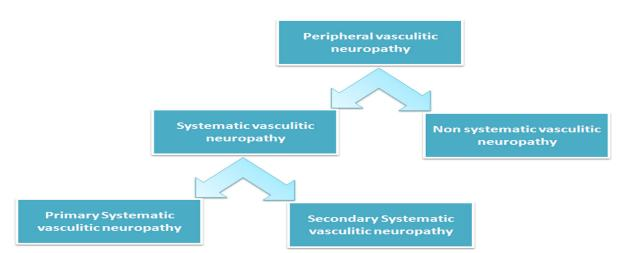

Figur1. Classification of peripheral vasculitic neuropathy

In some types of systemic vasculitis about 60 % of patients have peripheral nervous system (PNS) involvement (4). In some patients peripheral neuropathy is the first or the only clinical manifestation of vasculitis. It can be concluded from various researches that about 30% of vasculitis causes limitations in PNS involvement. Peripheral neuropathy could be presented as a systemic vasculitis or as a non-systemic and isolated disorder in peripheral nervous system, without any serologic abnormality. VPNs (vasculitic peripheral neuropathies) have a heterogeneous etiology. In VPN a necrotizing and inflammatory process leads to luminal narrowing of the vasa nervorum and the appearance of ischemic lesions in peripheral nerves (5,6).

There are two theories for VPN mechanism, first one is the immune complexes deposition in vasa nervorum and the second one is the cell mediated immunity activation (7). Leukocytoclastic reaction has been known as the main mechanism for vessel injury in VPN, in recent years strong evidences have been found which have considered a more important role for immune mediated pathology. Antigen antibody complexes can activate the complement in circulation and lead to produce chemotactic elements. T cell-mediated reactions against endoneurial and epineurial are other parts of immune mediated injury in VPN. VPN could be diagnosed by biopsy. Some features may be suggestive of VPN, like: axonal nerve degeneration, wallerian-like degeneration, and diameter irregularity of nerve. Though in some cases biopsy might not be diagnostic and only demonstrates the axonal damage (4-7).

Discussion

Peripheral (PNS) nervous system destruction during systemic vasculitides should be considered due to its frequency and early occurrence in vasculitis progression (5). VPN affects both genders equally. Mean age of patients with VPN is 62 years. VPN clinical manifestations could be evaluated in two categories: neurologic and systemic features. Neurologic examination demonstrates dysesthesia, paresthesia and muscle weakness or pain, these signs and symptoms might be acute or chronic. First affected nerves are the longest one. The peroneal, tibial, ulnar and median nerves are the most involved nerves. Vasculitic peripheral neuropathies are sensory or sensory-motor neuropathies; pure motor neuropathy is very rare. Three patterns of PNS damage of VPN are: distal symmetric polyneuropathy, mononeuritis multiplex and asymmetric polyneuropathy (4).

Distal symmetric polyneuropathy is not

common and has a symmetric stockingglove pattern in which distal parts of axons are involved firstly. Mononeuritis multiplex occurs in 10 to 15% of VPN and presents as hand or foot drop. It is important to diagnose this neuropathy, due to its leprosy, lyme and diabetes-like symptoms. Asymmetric polyneuropathy is the most frequent pattern (60%). Cranial and facial nerves involvements might happen in some patients as a part of VPN (8).

Imaging studies are not necessary for VPN diagnosis, but must be considered in suspected cases such as spinal nerve root lesion to roll out the differential diagnoses. There is no specific laboratory test for peripheral neuropathy in vasculitis. Electrodiagnostic tests are a fundamental in diagnosis of any neuropathy, particularly VPN. These tests could localize and estimate nerve involvement distribution and degree (9).

There are some discriminating electrophysiologic manifestations for different types of neuropathies. Nerve or muscle biopsy is recommended in doubtful clinical or electrophysiological outcome, but in most cases electrodiagnostic test and physical examinations are sufficient to distinguish the VPN diagnosis (3). In Table 1 clinical features and treatment of VPN have been shown in different studies.

Author	Asakura (10)	Collins (7)	Jamilloux (11)	Mathew (12)
Publication year	2013	2003	2013	2007
Title	Neurological involvement in Wegener's granulo- matosis	Nonsystemic vasculit- ic neuropathy: insights from a clinical cohort	Immunological profiles determine neurolog- ical involvement in Sjögren's syndrome	Treatment of vascu- litic peripheral neu- ropathy: a retro- spective analysis of outcome
Vasculitis type	Wegener's granulo- matosis	Nonsystemic vasculit- ic neuropathy	Sjögren's syndrome	_
VPN	Multiple mononeu- ropathy and multiple cranial neuropathy	Overlapping involve- ment of multiple nerves	Sensorimotor neuropm athy and mononeuritis multiplex	_
VPN treat- ment	_	Corticosteroid monotherapy, cyclo- phosphamide for >6 months	Corticosteroids and im- munosuppressive drugs	Prednisolone, cyclo- phosphamide

Table 1. Clinical features and treatment of VPN

Corticosteroids, immunosuppressive drugs, plasmapheresis, penicillamine, infliximab, and immunoglobulin are the most used treatments in Sjogren's neuropathy, however in most cases the treatment depends on the vasculitis severity and activity. Axonal damage recovery needs a long time management which is not possible in all patients (12).In secondary VPNs, treatment is focused on treating the predisposing and confounder factors such as infections or malignancies.

The first line treatment of non systemic VPNs is corticosteroid agents, but these drugs might worsen VPNs or systemic vasculitis. Cyclophosphamide with steroid combination is recommended as a useful remission induction treatment. In maintenance therapy period cyclophosphamide could be replaced by azathioprine or methotrexate. This treatment must be continued at least one year after the remission (7). In primary or secondary vasculitis neuropathy treatment method depends on the systemic disease severity, but cyclophosphamide with steroid combination is the first line choice in many cases.

In infectious base VPNs short term corticosteroid therapy with at least 6 months anti viral drugs is recommended and plasmapheresis must be considered in resistant patients.

Anti-TNF alpha and Rituximab are the recommended agents in progressive disease.

Pain control medications and physical rehabilitation are necessary in many patients even after appropriate VPN management (13). Patients` prognosis is related directly to early diagnosis and management. It seems that neurologic outcome and deficits are worse in systematic vasculitis neuropathy (14).

In conclusion obtaining accurate and early preventive and therapeutic strategies in patients with systemic vasculitis could reduce the vasculitis peripheral neuropathy burden.

Conclusion

Peripheral nervous system (PNS) destruction during systemic vasculitides should be considered due to its frequency and early occurrence in vasculitis progression.

Acknowledgement

We would like to thank Clinical Research Development Center of Ghaem Hospital for their assistant in this manuscript. This study was supported by a grant from the Vice Chancellor for Research of the Mashhad University of Medical Sciences for the research project as a medical student thesis with approval number of 910162.

References

- 1. Pagnoux C, Guillevin L. Peripheral neuropathy in systemic vasculitides. Curr Opin Rheumatol. 2005;17:41-48.
- 2. Gorson KC. Vasculitic neuropathies: an update. Neurologist. 2007;13:12-19.
- Vrancken AF, Notermans NC, Jansen GH, et al. Progressive idiopathic axonal neuropathya comparative clinical and histopathological study with vasculitic neuropathy. J Neurol. 2004;251: 269-278.
- Collins MP, Dyck PJ, Gronseth GS, et al. Peripheral Nerve Society Guideline on the classification, diagnosis, investigation, and immunosuppressive therapy of non-systemic vasculitic neuropathy: executive summary. J Peripher Nerv Syst. 2010;15:176-184.
- Finsterer J. Systemic and non-systemic vasculitis affecting the peripheral nerves. Acta Neurol Belg. 2009;109:100-113.
- Rossi CM, Di Comite G. The clinical spectrum of the neurological involvement in vasculitides. J Neurol Sci. 2009;285:13-21.
- Collins MP, Periquet MI. Isolated vasculitis of the peripheral nervous system. Clin Exp Rheumatol. 2008;26:S118-130.
- Correia Cda C, Teixeira HM, Melo RV. 8. Vasculitic neuropathy presenting as Churg-Strauss paraneoplastic syndrome: a rare association. Arq Neuropsiquiatr. 2011;69:994-995.
- Fauchais AL, Magy L, Vidal E. Central and peripheral neurological complications of primary Sjögren's syndrome. Presse Med. 2012; 41:e485-493.
- Asakura K, Muto T. Neurological involvement in Wegener's granulomatosis. Brain Nerve. 2013; 65:1311-1317.
- Jamilloux Y, Magy L, Hurtevent JF, et al. Immunological profiles determine neurological involvement in Sjögren's syndrome. Eur J Intern Med. 2013. [Epub ahead of print]
- 12. Mathew L, Talbot K, Love S, et al. Treatment of vasculitic peripheral neuropathy: a retrospective analysis of outcome. QJM. 2007;100:41-51.
- 13. Misra UK, Kalita J, Nair PP. Diagnostic approach to peripheral neuropathy. Ann Indian Acad Neurol. 2008;11:89-97.
- Sampaio L, Silva LG, Terroso G, et al Vasculitic neuropathy. Acta Reumatol Port. 2011; 36:102-109.

Conflict of Interest

The authors declare no conflict of interest.